Clinicopathological and Immunohistochemical Analysis of Lung Cancer Biopsies at a Tertiary Care Centre in Central Gujarat, India

YOGITA VRAJLAL KARELIYA¹, NEEMA ANKUR RANA², SRILAKSHMI PREMNATH HIRYUR³, HELLY DILIPBHAI PATEL⁴,

(CC) BY-NC-ND

Pathology Section

ABSTRACT

Introduction: Lung biopsy is a reliable and highly accurate tool for diagnosing and subtyping lung lesions. Two-thirds of lung cancer patients present with advanced disease, and small biopsies remain the main diagnostic tool. Histopathological and immunohistochemical examination of lung biopsies plays an important role in accurately diagnosing lung malignancies.

ROSHNI ASHOKBHA PATEL⁵, SAMIKSHA RAOSAHEB SHINDEGALWEKAR⁶

Aim: The aim of present study was to analyse the clinic opathological and immunohist ochemical features of lung cancer.

Materials and Methods: This cross-sectional study was conducted in the Department of Pathology, Medical College, Baroda, over a period of two years and three months, from March 2019 to May 2021. A total of 53 cases of malignant lung cancer biopsies were included in this study. Clinical parameters, such as patient age, complaints, smoking history, clinical presentation, radiological findings, histopathology reports, and IHC findings, were retrieved. All cases underwent histopathological examination, and tumour typing was done according to the WHO classification 2021 of lung tumours. Immunohistochemistry (IHC) markers like CK5/6, CK7, TTF1, P63, synaptophysin, chromogranin, and pankeratin were used for further subtyping. Data analysis was done by Microsoft Excel 2019 spreadsheet.

Results: A total of 53 cases of malignant lung cancer were included in this study. Of these, 38 (71.69%) cases were male, and 15 (28.30%) cases were female. 43 (81.13%) cases were over 50 years old, with a mean age of 61 years. After IHC, adenocarcinoma was seen in 27 cases (50.9%), followed by Squamous Cell Carcinoma (SCC) in 19 cases (35.8%), five cases of small cell carcinoma, one case of large cell neuroendocrine carcinoma, and one case of Non Small Cell Carcinoma. Not Otherwise Specified (NSCC-NOS). In adenocarcinoma, positivity for CK7, TTF1, and p63 was 100%, 74.07%, and 16.6%, respectively. In squamous cell carcinoma, positivity for CK5/6 and p63 was 100% and 78.94%, respectively.

Conclusion: In the present study, the majority of cases were males. Adenocarcinoma was the most common subtype of Non Small Cell Lung Cancer (NSCLC). A panel of IHC markers is helpful in differentiating NSCLC into adenocarcinoma and squamous cell carcinoma on small true-cut lung biopsies. CK5/6 and p63 aid in detecting squamous cell carcinoma, while CK7 and TTF-1 help in detecting adenocarcinoma. The recommended immunohistochemical profile for NSCLC includes TTF1, CK5/6, CK7, and p63.

Keywords: Immunohistochemical markers, Lung biopsy, Non small cell carcinoma

INTRODUCTION

Lung cancer is the second most commonly diagnosed and the leading cause of cancer deaths in 2020. Lung cancer is the leading cause of morbidity and mortality in men, whereas in women, it ranks third [1]. The prevalence of lung cancer in India appears to be increasing compared to the Western world. According to the Indian Council of Medical Research Cancer registry, 57,795 new cases were reported in 2010. The number of cases is expected to rise sharply to 81,219 cases among males and 30,109 in females by 2025 [2,3]. Lung biopsy is reliable with high accuracy for the diagnosis and subtyping of lung lesions. Histopathological and immunohistochemical examination of lung biopsy plays an important role in making a correct and accurate diagnosis of lung malignancy [4]. In the 2015 WHO classification, there was more emphasis on using immunohistochemical markers for the accurate classification of lung cancers [5,6]. In the recent 2021 WHO classification, there is an emphasis on advances in molecular pathology across all tumour types and recommends routine testing of lung tumour biopsies for the presence of driver mutations/fusions in the EGFR, ALK, ROS1, BRAF, V600E, NTRK1-3, RET, KRAS, and MET genes with PD-L1 by immunohistochemistry [7]. The availability of targeted therapies has created a need for precise subtyping of NSCC. Differentiating between adenocarcinoma and squamous cell carcinoma is now important because new therapies have been developed that have different therapeutic or adverse effects depending on the histologic type. By using immunohistochemistry, we can minimise the rate of NSCC-not otherwise specified diagnoses in small biopsy specimens.

Two-thirds of lung cancer patients present in advanced stages, and small biopsy remains the main tool for diagnosis [8]. On histology, according to guidelines for small biopsy, lung cancers are broadly classified into small cell and NSCC. The main histological subtypes of NSCC are squamous cell carcinoma, adenocarcinoma, and NSCC-NOS type. CK5/6, p63, and p40 are commonly used IHC markers for squamous cell carcinoma, while TTF1, Napsin A, and CK7 are used for adenocarcinoma. Synaptophysin, chromogranin A, and pankeratin are IHC markers used for small cell carcinoma of the lung [9]. The aim of the present study is to perform a clinicopathological analysis of lung cancers on true-cut biopsy samples, first based on histology and then with IHC using different relevant markers such as CK5/6, CK7, TTF1, P63, synaptophysin, chromogranin A, and pankeratin. Through the present study, the authors aim to recommend an optimal panel of IHC markers for the precise diagnosis of lung cancers.

MATERIALS AND METHODS

This cross-sectional study was conducted in the Department of Pathology, Medical College, Baroda, over a period of two years and three months from March 2019 to May 2021. A total of 53 cases of lung cancer biopsies were included in this study. Detailed clinical history, such as patients' age, complaints, smoking history, clinical presentation, and other investigations, was retrieved. Cases diagnosed as NSCC, adenocarcinoma, squamous cell carcinoma, and small cell carcinoma were included in the study, while cases diagnosed as lymphoma, sarcoma, improperly fixed biopsy samples, non-neoplastic lesions, biopsy containing only necrotic tissue, or absence of tumour tissue in the biopsy specimen were excluded.

Grossing of all lung biopsy specimens submitted was done with precision. After proper tissue processing, sections of 3 to 4 μ m were obtained from the submitted biopsy specimens. The sections were stained routinely with Haematoxylin and Eosin Stain (H&E). All cases underwent histopathological examination, and the typing of tumours was done according to the WHO classification 2021 of lung tumours [7].

The distinction between adenocarcinoma and squamous cell carcinoma is based on standard morphological criteria. For squamous cell carcinoma, keratinisation, pearl formation, and intercellular bridges are important criteria, while for adenocarcinoma, glandular differentiation with lepidic, papillary, micropapillary, solid growth pattern, or intracellular mucin are important. Sometimes, this distinction may be difficult on small lung biopsies where defining glandular or squamous features are subtle or focal. These cases were classified as NSCC-NOS. For small cell carcinoma, morphological features include small to medium-sized cells, nuclear features like finely dispersed chromatin, molding, indistinct nucleoli, a high mitotic rate, and the presence of crushed artifact [6,10].

IHC markers like CK5/6, CK7, TTF1, P63, synaptophysin, chromogranin, and pankeratin were used for further subtyping. Primary antibodies from the Biogenix company were used, including EP67 and EP24 for CK5/6, OVTL12/30 for CK7, SP141 for TTF1, 4A4 for p63, synapto88 for synaptophysin, LK2H10 for chromogranin A, and AE1/AE3 for pankeratin. Known external positive controls were kept for each marker, prepared from squamous cell carcinoma of oral mucosa for CK5/6, p63, and pankeratin, lung adenocarcinoma for TTF1, gastric adenocarcinoma for CK7, and neuroendocrine tumour for synaptophysin and chromogranin A. Negative controls were done by excluding the primary antibody and replacing it with Phosphate-buffered Saline (PBS). CK5/6, CK7, and pankeratin show cytoplasmic positivity. TTF1 and p63 show nuclear staining positivity, while synaptophysin and chromogranin A give granular cytoplasmic staining.

A 3-4 µm thick section was taken from a representative paraffinembedded block. IHC for various markers was performed on poly-L-lysine-coated slides. The slides were placed on a hot plate (65°C) for 30 to 45 minutes for deparaffinisation. Antigen retrieval was done using the Heat Induced Epitope Retrieval (HIER) method with a microwave at 900 W for 20 minutes, followed by 540 W for 20 minutes. Citrate buffer solution at pH 9 was used for antigen retrieval. The slides were allowed to cool at room temperature for 45 minutes and then washed with phosphate buffer in a humidifier box. Peroxidase block and power block were applied for 10 minutes. One drop of primary antibody was applied to the tissue and incubated for one hour for cytoplasmic antibodies and 1.5 hours for nuclear antibodies. Then a polymer Horseradish Peroxidase (HRP) as secondary antibody was applied to the tissue for 30 minutes, followed by phosphate buffer wash. Freshly made 3,3'-Diaminobenzidine (DAB) solution was applied to the tissue for 10 minutes, followed by phosphate buffer and washed with distilled water. The sections were then stained with hematoxylin and mounted with DPX solution.

The lung biopsies were scored as negative (no reactivity) in tumour cells versus focal positivity (labeling in the minority of cells) and diffuse positivity (labeling in the majority of cells) without exact quantification [10]. For non-small cell lung carcinoma, TTF1, CK7, CK5/6, and p63 were used to differentiate between adenocarcinoma and squamous cell carcinoma, and for small cell carcinoma, synaptophysin, chromogranin A, and pankeratin were used. IHC interpretation was done according to the expression of IHC markers shown in [Table/Fig-1].

STATISTICAL ANALYSIS

Each case's data was entered into a Microsoft Excel 2019 spreadsheet and analysed.

RESULTS

A total of 53 cases were included in this study. Of these, 38 (71.69%) cases were male, and 15 (28.30%) cases were female. 43 (81.13%) cases were over 50 years old. The mean age was 61 years. In terms of age distribution, the maximum number of cases was 18 (33.96%) in the 61-70 years age group, followed by 16 (30.18%) cases in the 51-60 years age group. There were 9 (16.98%) cases in the 71-90 years age group, 7 (13.2%) cases in the 41-50 years age group, and 3 (5.66%) cases in the 31-40 years age group [Table/Fig-2]. In the present study, chest pain (28 cases) and breathlessness (27 cases) were the most common symptoms, followed by cough (16 cases) and fever (9 cases).

Haemoptysis was present in three cases, hoarseness of voice in two cases, and weight loss in four cases. Out of 53 cases, 36 (67.9%) cases were associated with smoking, and 17 (32.0%) cases were seen in non smokers [Table/Fig-2]. In CECT findings, the right lung was most commonly involved in 29 (54.71%) cases, the left lung was involved in 17 (32.02%) cases, and bilateral lung involvement was seen in 7 (13.2%) cases [Table/Fig-2]. 31 (58.50%) cases presented with a mass lesion, followed by combined presentation in 15 (28.30%) cases, 4 (7.54%) cases with pleural effusion, and 3 (5.66%) cases presented with metastasis to other organs such as the liver, adrenal glands, vertebrae, brain, and opposite lung.

The most common malignancy was adenocarcinoma in 27 cases (50.9%), followed by squamous cell carcinoma in 19 cases (35.8%). Squamous cell carcinoma was most commonly seen in males, with 17 cases, whereas only two female patients had squamous cell carcinoma. Adenocarcinoma was the most common subtype in female patients, with 13 out of 15 females having adenocarcinoma. All cases of small cell carcinoma were seen in male patients [Table/Fig-2]. On H&E diagnosis, 35 cases were diagnosed as NSCC, seven cases were adenocarcinoma, six cases were squamous cell carcinoma, and 5 cases were small cell carcinoma [Table/Fig-3]. The final diagnosis was given based on the positivity of IHC markers shown in [Table/Fig-1]. Out of the 35 cases initially diagnosed as

IHC Diagnosis	TTF1	CK7	CK5/6	p63	Synaptophysin	Chromogranin A	
SCC	Negative	Negative (focal positivity may be present)	Positive	Positive	Negative	Negative	
Adenocarcinoma Positive (some cases may be negative)		Positive	Negative (focal positivity may be present)	Variable (-/+)	Negative	Negative	
Small cell carcinoma	Positive (some cases may be negative)	Negative	Negative	Negative	Positive	Positive	

[Table/Fig-1]: Different IHC markers interpretation and Diagnosis according to expression of IHC markers.

Yogita Vrajlal Kareliya et al., Clinopathological and Immunohistochemical Study of Lung Biopsy

Parameters		Total No. of cases=53	Squamous cell carcinoma (n=19)	Adenocarcinoma (n=27)	Small cell carcinoma (n=05)	Large cell carcinoma (n=01)	Non small cell carcinoma (n=01)
Age (in years)	31 to 40	3 (5.6%)	00	03 (11.11%)	00	00	00
	41 to 50	7 (13.2%)	02 (10.5%)	02 (7.40%)	02 (40.0%)	00	01 (100%)
	51 to 60	16 (30.18)	06 (31.5%)	08 (29.62%)	01 (20.0%)	01 (100%)	00
	61 to 70	18 (33.96%)	08 (42.10%)	08 (29.62%)	02 (40.0%)	00	00
	71 to 80	8 (15.09%)	02 (10.5%)	06 (22.22%)	00	00	00
	81 to 90	1 (1.8%)	01 (5.2%)	00	00	00	00
	Males	38 (71.69%)	17(89.47%)	14 (51.85%)	05 (100%)	01 (100%)	01 (100%)
Sex	Females	15 (28.30%)	02 (10.53%)	13 (48.15%)	00	00	00
History of smoking	Non smokers	17 (32.07%)	02 (10.52%)	12 (44.44%)	01 (20.0%)	01 (100%)	01 (100%)
	Smokers	36 (67.92%)	17 (89.47%)	15 (55.55%)	04 (80.0%)	00	00
Symptoms	Chest pain	28 (52.83%)	07 (36.8%)	16 (59.26%)	03 (60.0%)	01 (100.0%)	01 (100%)
	Breathlessness	27 (50.94%)	08 (42.10%)	15 (55.55%)	04 (80.0%)	00	01 (100%)
	Cough	16 (30.18%)	08 (42.10%)	06 (22.22%)	01 (20.0%)	01 (100%)	00
	Fever	9 (16.98%)	02 (10.52%)	05 (18.52%)	02 (40.0%)	00	00
	Anorexia	7 (13.20%)	03 (15.78%)	03 (11.11%)	01 (20.0%)	00	00
	Weight loss	4 (7.54%)	02 (10.52%)	02 (7.40%)	00	00	00
	Haemoptysis	3 (5.66%)	03 (15.78%)	00	00		
	Hoarseness	2 (3.77%)	01 (5.3%)	01 (3.70%)	00	00	00
Site of lung cancer	Right lung	29 (54.71%)	12 (63.15%)	14 (51.85%)	02 (40.0%)	00	01 (100%)
	Left lung	17 (32.07%)	03 (15.78%)	10 (37.03%)	03 (60.0%)	01 (100%)	00
	Both lungs	07 (13.20%)	04 (21.05%)	03 (11.11%)	00	00	00
Radiological	Mass	31(58.50%)	15 (78.94%)	11 (40.74%)	03 (60.0%)	01 (100%)	01 (100%)
	Pleural effusion	04 (7.54%)	00	04 (14.81%)	00	00	00
presentation	Collapse	03 (5.66%)	00	03 (11.11%)	00	00	00
	Combined	15 (28.30%)	04 (21.05%)	09 (33.33%)	02 (40.0%)	00	00

nocarcinoma	Squamous cell carcinoma	Small cell carcinoma	Large cell neuroendocrine	Non Small Cell Carcinoma	
		ou.oa	carcinoma	(NOS)	Total No. of cases
18	15	00	01	01	35
02	04	00	00	00	06
07	00	00	00	00	07
00	00	05	00	00	05
27	19	05	01	01	53
	02 07 00 27	02 04 07 00 00 00	02 04 00 07 00 00 00 00 05 27 19 05	02 04 00 00 07 00 00 00 00 00 00 00 27 19 05 01	02 04 00 00 00 07 00 00 00 00 00 00 00 00 00 27 19 05 01 01

NSCC, 18 cases were diagnosed as adenocarcinoma [Table/Fig-4]. Fifteen cases were diagnosed as squamous cell carcinoma [Table/Fig-5]. One case was diagnosed as large cell neuroendocrine carcinoma, and one case was NSCC (NOS) type. All seven cases of adenocarcinoma on histology were confirmed as ADC on IHC. Out of the six cases of squamous cell carcinoma, four cases were confirmed as squamous cell carcinoma on IHC, while two cases were diagnosed as adenocarcinoma on IHC [Table/Fig-3].

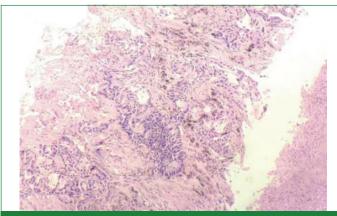

[Table/Fig-4]: Adenocarcinoma in tru-cut biopsy (H&E stain 100 X)

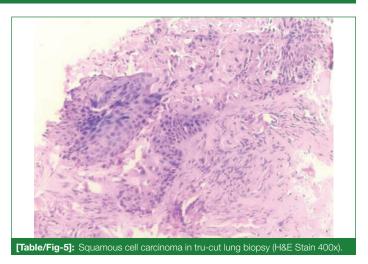

The positivity of different IHC markers among the squamous cell carcinoma cases (n=19) is shown in [Table/Fig-6]. Out of the 19 cases of squamous cell carcinoma, 15 cases were positive for CK5/6 and p63 and negative for TTF1 [Table/Fig-7,8]. Four cases showed focal positivity for CK7. All 27 cases of adenocarcinoma showed positivity for CK7 [Table/Fig-9], and nine cases showed focal positivity for CK5/6. The positivity of different IHC markers among the

IHC markers	Squamous cell carcinoma (n=19)		Adenocarcinoma (n=27)		Small cell carcinoma (n=05)		Large cell neuroendocrine carcinoma (n=01)		Non small cell carcinoma NOS (n=01)	
	No. of positive cases (%)	No. of negative cases (%)	No. of positive cases (%)	No. of negative cases (%)	No. of positive cases (%)	No. of negative cases (%)	No. of positive cases (%)	No. of negative cases (%)	No. of positive cases (%)	No. of negative cases (%)
CK 7	4 (21.05)	15 (78.94)	27 (100)	00 (00)	-	-	-	-	-	01 (100)
CK 5/6	19 (100)	00 (00)	09 (33.3)	18 (66.66)	-	-	-	-	-	01 (100)
P63	15 (78.94)	04 (21.05)	02 (16.6)	10 (83.33)	-	-	-	-	-	01 (100)
TTF 1	00 (00)	15 (100)	20 (74.07)	07 (25.92)	03 (100)	-	-	01 (100)	-	01 (100)
Synaptophysin	-	-	-	-	04 (80)	01 (20)	01 (100)	00 (00)	-	01 (100)
Chromogranin A	-	-	-	-	04 (80)	01 (20)	01 (100)	00 (00)	-	01 (100)
Pankeratin					03 (75) (perinuclear	01 (25%)	-	-	01 (100)	00 (00)

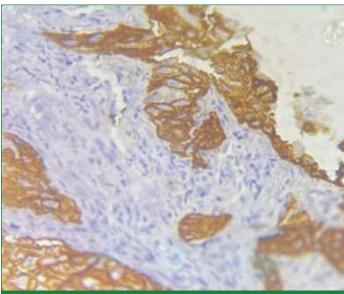

[Table/Fig-7]: CK5/6 cytoplasmic positivity in squamous cell carcinoma (IHC stain 400x).

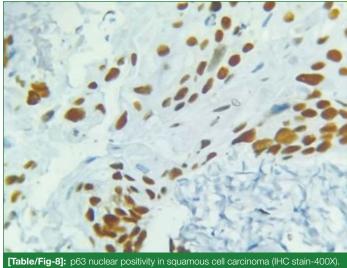

adenocarcinoma cases (n=27) showed that 20 cases were positive for TTF1 [Table/Fig-10]. Two cases showed positivity for p63.

DISCUSSION

The lungs are involved by a wide variety of inflammatory, infectious, and neoplastic pathological conditions and are almost always involved secondarily as a terminal event of cardiovascular diseases [11]. Lung biopsy is widely used for the diagnosis and management of diverse pulmonary diseases. The principal methods for obtaining lung tissue for histomorphology, immunohistochemical, and molecular studies are transbronchial lung biopsy, open lung biopsy, and CT-guided core needle biopsy [12]. In the present study, 38 (71.69%) cases were

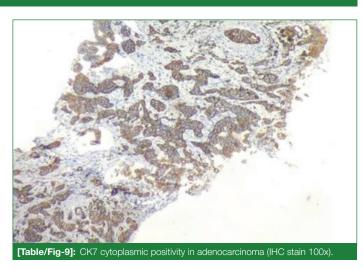

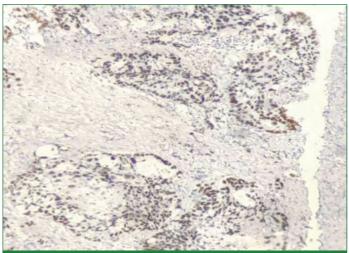

[Table/Fig-10]: TTF1 nuclear positivity in adenocarcinoma (IHC Stain 100x).

male, and 15 (28.30%) cases were female, resulting in a sex ratio of 2.53:1. Pandhi N et al., reported a male-to-female ratio of 2.7:1 in their study, Dhandapani S et al., reported 3.9:1, and Noronha V et al., reported 3.5:1 [13-15]. The majority of lung cancer patients presented after the age of 50. In the present study, 16 (30.18%) cases were between 51 to 60 years old, and 18 (33.96%) cases were between 61 to 70 years old. Varma A et al., reported 36.5% of cases in the 51 to 60 years age group and 30.7% of cases in the 61 to 70 years age group [16].

In the present study, the most common symptoms were chest pain in 52.83% of patients, followed by breathlessness in 50.94% of patients. Sarfraz S et al., reported chest pain in 49.25% of cases and breathlessness in 37.31% of cases, while Kumar M et al., reported chest pain in 68.2% of cases and breathlessness in 70.19% of cases [17,18]. Other clinical symptoms included cough in 30.18% of patients, weight loss in 7.54% of patients, and hemoptysis in 5.66% of patients. In the present study, 67.9% of cases were associated with smokers, and 32.0% of cases were seen in non-smokers, which was comparable to Varma et al., findings of 65.38% [16]. In the present study, 89.47% of cases of squamous cell carcinoma and 80% of cases of small cell carcinoma were associated with smoking, which is similar to the study conducted by Mandal SK et al., where 91.9% of squamous cell carcinoma cases and 77.6% of small cell carcinoma cases were associated with smoking [19]. Additionally, 55.55% of cases of adenocarcinoma were associated with smoking in the present study. Mandal SK et al., reported 56.4% of cases, and Noronha V et al., reported 35.5% of cases, where adenocarcinoma was associated with smoking [15,19]. Sharma CP et al., and Mandal SK et al., found that the most common location of lung cancer was the right lung [19,20]. In the present study, it was observed that in 54.71% of cases of lung cancers, the right lung was involved, and in 32.07% of cases, the left lung was involved. These findings are comparable to the study conducted by Sharma CP et al., and Mandal SK et al., where they observed that in 54.2% and 60.3% of cases, the right lung was involved, and in 38.3% and 39.1% of cases, the left lung was involved, respectively [19,20].

The most common radiological presentation seen in the present study was a mass lesion (58.50%), followed by combined (28.3%), pleural effusion (7.54%), and collapse/consolidation (5.66%) cases. Mandal SK et al., reported mass lesion in 70.04% of cases, combined in 19.82% of cases, pleural effusion in 3.08% of cases, and collapse/consolidation in 6.6% of cases, while Rawat J et al., reported 40.31%, 8.37%, 4.43%, and 40.89%, respectively [19,21]. Metastasis was seen in 28.3% of cases, while Mandal SK et al., reported it as 32.5% [19].

In the present study, the majority of cases were adenocarcinoma (27 cases, 50.97%), followed by squamous cell carcinoma (19 cases, 35.84%), small cell carcinoma (5 cases, 9.43%), large cell neuroendocrine carcinoma (1 case, 1.88%), and NSCC NOS type (1 case, 1.88%). Noronha et al., found the cases of adenocarcinoma, squamous cell carcinoma, and small cell carcinoma to be 43.6%, 26.2%, and 8%, respectively, while Mandal SK et al., reported 52.63%, 22.8%, and 14.9%, respectively [15,22]. There has been a shift in the pathological distribution of NSCC and an increase in the incidence of adenocarcinoma, making it the predominant histological subtype of NSCC [15,22-24].

In the present study, TTF1 was positive in 20 cases (74.07%) of adenocarcinoma, which is similar to the study conducted by Alekhya M et al., (74%), Rathwa MR et al., (74%), and Bishop JA et al., (73%) [25-27]. Studies done by Mukhopadhyay S et al., (80%), Zhao W et al., (80%), Gurda GT et al., (84.5%), and Brunnström H et al., (92%) reported a higher percentage of positivity for TTF1 [28-31]. The variability in the expression of TTF1 is because it is better expressed in well and moderately differentiated adenocarcinoma and less expressed in poorly differentiated adenocarcinoma [30,32].

CK7 positivity was observed in all cases of adenocarcinoma (100%). Similar findings were noted by Zhao W et al., (100%), Mukhopadhyay S et al., (100%), and Brunnström H et al., (100%) [28,29,31]. Twenty cases of adenocarcinoma showed positivity for both CK7 and TTF1, while seven cases showed positivity only for CK7. A similar finding was also seen in the study conducted by Alekhya M et al., [25]. CK7 could diagnose ADCs with 100% sensitivity but low specificity. According to Gurda GT et al., in metastatic ADCs, CK7 showed better sensitivity than TTF-1 but less specificity [30].

Focal positivity of CK 5/6 was seen in 9 (33.3%) cases of adenocarcinoma. Out of these nine cases, five were positive for CK7 and TTF1, and the other four were CK7 positive but TTF1 negative. Alekhya M et al., Gurda GT et al., and Kargi A et al., also found focal positivity of CK5/6 in a subset of adenocarcinoma [25,30,33]. We found p63 focal positivity in two cases of adenocarcinoma out of 12 cases. Both of these cases were TTF1 and CK7 positive. P63

shows weak and focal expression in adenocarcinoma compared to strong and diffuse expression in squamous cell carcinoma [28].

CK5/6 positivity was observed in 19 (100%) cases of squamous cell carcinoma. Gurda GT et al., Brunnström H et al., and Sterlacci W et al., reported 100%, 98%, and 99.2% respectively, which is comparable to our study [30,31,34]. CK5/6 sensitivity was reported from 75% to 100% in various studies [30,31,34]. Diffuse positivity of p63 was noted in 15 (78.94%) cases of squamous cell carcinoma, and it was negative in 4 (21.05%) cases. Rathwa MR et al., and Kargi A et al., revealed 82.05% and 61% positivity, respectively [26,33]. Gurda GT et al., reported 91.75%, Brunnström H et al., reported 97%, and Sterlacci et al., reported 99.2% positivity for p63 [28-31,34]. Mukhopadhyay S et al., and Zhao W et al., reported 100% positivity for p63 [28,29,31,34]. All cases diagnosed as squamous cell carcinoma were negative for TTF1. Mukhopadyay et al., Zhao W et al., and Downey P et al., did not find positivity for TTF1 in squamous cell carcinoma, which is similar to our study [28,29,35]. According to Rekhtman et al., this TTF-1/p63 profile overlaps between adenocarcinoma and squamous cell carcinoma. This profile is seen in only a small subset of both tumour types, and with the additional application of CK5/6, these cases can be differentiated [10]. Five cases of small cell carcinoma were diagnosed on histology. Out of these five cases, four (80%) showed positivity for synaptophysin, and four (80%) showed positivity for chromogranin A. Bhatti V et al., reported 100% positivity for both synaptophysin and chromogranin A, and Gkika E et al., observed 80% and 63% positivity, respectively [36,37]. Perinuclear dot-like positivity with pankeratin was observed in three cases of small cell carcinoma of the lung [10]. TTF1 was applied to three cases, and all three cases (100%) were positive, which is comparable to Gkika E et al., who observed 90% positivity, and Bhatti V et al., who observed 89% positivity [36,37].

One case in our study was diagnosed as large cell neuroendocrine carcinoma, which was positive for synaptophysin and chromogranin A and negative for TTF1, CK7, CK5/6, and CD45. One case in our study was reported as non-small cell carcinoma NOS type, in which all markers were negative except pankeratin.

An accurate classification of lung tumours in small biopsy specimens is difficult due to scanty tumour cells, lack of a characteristic architectural pattern, differentiation, and heterogeneity of the tumour. Under these circumstances, the use of appropriate immunohistochemistry markers plays an invaluable role in the subclassification of NSCLC, that is, adenocarcinoma and squamous cell carcinoma [4]. The present study highlight the importance of IHC markers for the confirmative diagnosis of lung cancers on biopsy specimens, and the authors recommend the optimal panel of IHC markers CK5/6, CK7, TTF1, and p63 for NSCLC to differentiate between adenocarcinoma and squamous cell carcinoma. In the present study, CK5/6 showed 100% positivity, while p63 showed 78.94% positivity in squamous cell carcinoma, and CK7 showed 100% positivity, while TTF1 showed 74.07% positivity in adenocarcinoma cases. Synaptophysin, chromogranin A, and pankeratin are IHC markers used for the diagnosis of small cell carcinoma of the lung.

In lung cancer, targeted therapies depend on the accurate histological subclassification of the tumour. Recently, the therapeutic strategy has changed from traditional tumour stage-based approaches to histomorphology, immunohistochemistry, and genetic mutation-guided targeted therapies. The discovery of Epidermal Growth Factor Receptor (EGFR) gene mutations and tyrosine kinase inhibitors in adenocarcinoma highlights the critical role of accurate classification of the tumour. The EGFR inhibitors gefitinib and erlotinib are effective in adenocarcinoma. The antivascular endothelial growth factor agent bevacizumab is contraindicated in squamous cell carcinoma due to a higher incidence of pulmonary hemorrhage than in non-squamous

carcinoma. There has not been a major discovery in the molecular characterisation of lung squamous cell carcinoma. Therapeutically targetable driver mutations remain elusive for patients with squamous cell carcinoma, but they may benefit from anti-programmed cell death protein-1/PD-L1 therapy, alone or in combination with chemotherapy [7,10,28].

Limitation(s)

The sample size of our study was small. Follow-up of every patient with regards to clinical improvement and autopsy findings of resected lung specimens for final histopathology reports were not available. Hence, sensitivity, specificity, positive predictive value, and negative predictive value could not be calculated in the present study. We had a limited number of IHC markers available, so the evaluation of ALK, ROS1, and PD-L1 was not possible.

CONCLUSION(S)

In the present study, adenocarcinoma is the most common subtype of NSCLC. The right lung was the most common location for lung cancer. In the past, squamous cell carcinoma was the most common subtype of lung cancer in India. Similar to the global trend, a pathological shift to adenocarcinoma has occurred in India. A panel of IHC markers is helpful in differentiating NSCLC into adenocarcinoma and squamous cell carcinoma on small truecut lung biopsies, which can influence the personalised treatment of the patient. CK5/6 and p63 help in detecting squamous cell carcinoma, while CK7 and TTF-1 help in detecting adenocarcinoma. The immunohistochemical profile recommended for NSCLC is TTF1, CK5/6, CK7, and p63.

REFERENCES

- [1] Sung H, Ferlay J, Siegel RL, Laversanne M, Soerjomataram I, Jemal A, et al. Global Cancer Statistics 2020: GLOBOCAN estimates of incidence and mortality worldwide for 36 cancers in 185 countries. CA Cancer J Clin. 2021;71(3):209-49. Available from: https://Doi.org/10.3322/caac.21660.
- [2] Takiar R, Nadayil D, Nandakumar A. Projections of number of cancer cases in India (2010-2020) by cancer groups. Asian Pac J Cancer Prev. 2010;11(4):1045-49. PMID: 21133622.
- [3] Nath A, Sathishkumar K, Das P, Sudarshan KL, Mathur P. A clinicoepidemiological profile of lung cancers in India-Results from the National Cancer Registry Programme. Indian J Med Res. 2022;155(2):264-272. Doi: 10.4103/ijmr. ijmr_1364_21. Erratum in: Indian J Med Res. 2022;156(1):168. PMID: 35946203; PMCID: PMC9629535.
- [4] Ao MH, Zhang H, Sakowski L, Sharma R, Illei PB, Gabrielson E, et al. The utility of a novel triple marker (combination of TTF1, napsin A, and p40) in the subclassification of non-small cell lung cancer. Hum Pathol. 2014;45(5):926-34. Doi: 10.1016/j.humpath.2014.01.005. Epub 2014 Jan 25. PMID: 24746197; PMCID: PMC4178947.
- [5] Travis WD, Brambilla E, Burke AP. WHO classification of Tumours of the Lung, Pleura, Thymus and Heart. 4th ed. Volume 7 Lyon: International Agency for Research on cancer IARC; 2015.
- [6] Travis WD, Brambilla E, Nicholson AG, Yatabe Y, Austin JHM, Beasley MB, et al; WHO Panel. The 2015 World Health Organization Classification of Lung Tumours: Impact of Genetic, Clinical and Radiologic Advances Since the 2004 Classification. J Thorac Oncol. 2015;10(9):1243-60. Doi: 10.1097/ JTO.0000000000000630. PMID: 26291008.
- [7] Nicholson AG, Tsao MS, Beasley MB, Borczuk AC, Brambilla E, Cooper WA, et al. The 2021 WHO classification of lung tumours: Impact of advances since 2015. J Thorac Oncol. 2022;17(3):362-87. Doi: 10.1016/j.jtho.2021.11.003. Epub 2021 Nov 20. PMID: 34808341.
- [8] Travis WD, Brambilla E, Noguchi M, Nicholson AG, Geisinger KR, Yatabe Y, et al. International association for the study of lung cancer/American thoracic society/European respiratory society international multidisciplinary classification of lung adenocarcinoma. J Thorac Oncol. 2011;6(2):244-85. Doi: 10.1097/JTO.0b013e318206a221. PMID: 21252716; PMCID: PMC4513953.
- [9] Wang JY, Wang XM, Xu XY, Li SR, Liu XL. Expression and significance of CK5/6, P63, P40, CK7, TTF-1, NapsinA, CD56 Syn and CgA in biopsy specimen of squamous cell carcinoma, adenocarcinoma and small cell lung carcinoma. Int J Morphol. 2020;38(2):247-51.
- [10] Rekhtman N, Ang DC, Sima CS, Travis WD, Moreira AL. Immunohistochemical algorithm for differentiation of lung adenocarcinoma and squamous cell carcinoma based on large series of whole-tissue sections with validation in small specimens. Mod Pathol. 2011;24(10):1348-59. Doi: 10.1038/modpathol.2011.92. Epub 2011 May 27. PMID: 21623384.
- [11] Tapparwal VK. Histopathological analysis of lung lesions at autopsy. J Adv Med Dent Scie Res 2014;2(3):245-248.

- [12] Lad N, Daveshwar M. Histopathological study of lung biopsy in association with immunohistochemistry. J Evolution Med Dent Sci. 2019;8(48):3609-12. Doi: 10.14260/jemds/2019/779.
- [13] Pandhi N, Malhotra B, Kajal N, Prabhudesai RR, Nagaraja CL, Mahajan N. Clinicopathological profile of patients with lung cancer visiting Chest and TB Hospital Amritsar. Sch J App Med Sci. 2015;3(2):802-09.
- [14] Dhandapani S, Srinivasan A, Rajagopalan R, Chellamuthu S, Rajkumar A, Palaniswamy P. Clinicopathological profile of lung cancer patients in teaching hospital in south India. J Cardiothorac Med. 2016;4:440-43.
- [15] Noronha V, Dikshit R, Raut N, Joshi A, Pramesh CS, George K, et al. Epidemiology of lung cancer in India: Focus on the differences between non-smokers and smokers: A single-centre experience. Indian J Cancer. 2012;49(1):74-81. Doi: 10.4103/0019-509X.98925. PMID: 22842172.
- [16] Varma A, Patidar R, Dosi S, Malpani G, Malukani K, Jain PK. Immunohistochemical staining by TTF-1 and P63 markers for typing of non small cell lung carcinomas: a three year study of a tertiary care health centre. International Journal of Contemporary Medical Research. 2018;5(3):18-22.
- [17] Sarfraz S, Gupta R, Bhardwaj S. Histopathological patterns of endobronchial lung biopsy specimen in lung cancer along with clinico-radiological correlation. International Journal of Contemporary Medical Research. 2018;5(11):2454-59.
- [18] Kumar M, Sharma DK, Garg M, Jain P. Clinicopathological profile of lung cancerchanging trends in India. Int J Res Med. 2016;5(2):57-62.
- [19] Mandal SK, Singh TT, Sharma TD, Amrithalingam V. Clinico-pathology of lung cancer in a regional cancer center in Northeastern India. Asian Pac J Cancer Prev. 2013;14(12):7277-81. Doi: 10.7314/apjcp.2013.14.12.7277. PMID: 24460288.
- [20] Sharma CP, Behera D, Aggarwal AN, Gupta D, Jindal SK. Radiographic patterns in lung cancer. Indian J Chest Dis Allied Sci. 2002;44(1):25-30. PMID: 11845930.
- [21] Rawat J, Sindhwani G, Gaur D, Dua R, Saini S. Clinico-pathological profile of lung cancer in Uttarakhand. Lung India. 2009;26(3):74-76. Doi: 10.4103/0970-2113.53229. PMID: 20442840; PMCID: PMC2862510.
- [22] Mondal SK, Nag D, Das R, Mandal PK, Biswas PK, Osta M. Computed tomogram guided fine-needle aspiration cytology of lung mass with histological correlation: A study in Eastern India. South Asian J Cancer. 2013;2(1):14-18. Doi: 10.4103/2278-330X.105881. PMID: 24455536; PMCID: PMC3876630.
- [23] Devesa SS, Bray F, Vizcaino AP, Parkin DM. International lung cancer trends by histologic type: Male: Female differences diminishing and adenocarcinoma rates rising. Int J Cancer. 2005;117(2):294-99. Doi: 10.1002/ijc.21183. PMID: 15900604.
- [24] Malik PS, Raina V. Lung cancer: prevalent trends & emerging concepts. Indian J Med Res. 2015;141(1):05-07. Doi: 10.4103/0971-5916.154479. PMID: 25857489; PMCID: PMC4405940.
- [25] Alekhya M, Rukmangadha N, Lakshmi AY, Manickavasagam M. Role of immunohistochemistry in the subtyping of non small cell lung carcinoma on true cut lung biopsies. Ann Pathol Lab Med. 2018;5(6):447-55.
- [26] Rathwa MR, Modi MB, Nilkanthe RG, Patel TS, Jetly DH. A detailed study of seventy cases of non-small cell carcinoma of lung, immunohistochemical study and its histo-cytological correlation. EC Pulmonology and Respiratory Medicine. 2016;2(3):113-22.
- [27] Bishop JA, Sharma R, Illei PB. Napsin A and thyroid transcription factor-1 expression in carcinomas of the lung, breast, pancreas, colon, kidney, thyroid, and malignant mesothelioma. Hum Pathol. 2010;41(1):20-25. Doi: 10.1016/j. humpath.2009.06.014. Epub 2009 Sep 8. PMID: 19740516.
- [28] Mukhopadhyay S, Katzenstein AL. Subclassification of non-small cell lung carcinomas lacking morphologic differentiation on biopsy specimens: Utility of an immunohistochemical panel containing TTF-1, napsin A, p63, and CK5/6. Am J Surg Pathol. 2011;35(1):15-25. Doi: 10.1097/PAS.0b013e3182036d05. PMID: 21164283.
- [29] Zhao W, Wang H, Peng Y, Tian B, Peng L, Zhang DC. ΔNp63, CK5/6, TTF-1 and napsin A, a reliable panel to subtype non-small cell lung cancer in biopsy specimens. Int J Clin Exp Pathol. 2014;7(7):4247-53. PMID: 25120805; PMCID: PMC4129040.
- [30] Gurda GT, Zhang L, Wang Y, Chen L, Geddes S, Cho WC, et al. Utility of five commonly used immunohistochemical markers TTF-1, Napsin A, CK7, CK5/6 and P63 in primary and metastatic adenocarcinoma and squamous cell carcinoma of the lung: A retrospective study of 246 fine needle aspiration cases. Clin Transl Med. 2015;4:16. Doi: 10.1186/s40169-015-0057-2. PMID: 25977750; PMCID: PMC4417108.
- [31] Brunnström H, Johansson L, Jirström K, Jönsson M, Jönsson P, Planck M. Immunohistochemistry in the differential diagnostics of primary lung cancer: an investigation within the Southern Swedish Lung Cancer Study. Am J Clin Pathol. 2013;140(1):37-46. Doi: 10.1309/AJCP50RDXSCSBTBO. PMID: 23765532.
- [32] Lau SK, Luthringer DJ, Eisen RN. Thyroid transcription factor-1: A review. Appl Immunohistochem Mol Morphol. 2002;10(2):97-102. Doi: 10.1097/00129039-200206000-00001. PMID: 12051643.
- [33] Kargi A, Gurel D, Tuna B. The diagnostic value of TTF-1, CK 5/6, and p63 immunostaining in classification of lung carcinomas. Appl Immunohistochem Mol Morphol. 2007;15(4):415-20. Doi: 10.1097/PAI.0b013e31802fab75. PMID: 18091384.
- [34] Sterlacci W, Savic S, Schmid T, Oberaigner W, Auberger J, Fiegl M, et al. Tissuesparing application of the newly proposed IASLC/ATS/ERS classification of adenocarcinoma of the lung shows practical diagnostic and prognostic impact. Am J Clin Pathol. 2012;137(6):946-56. Doi: 10.1309/AJCP77KMKJXNMPMS. PMID: 22586054.
- [35] Downey P, Cummins R, Moran M, Gulmann C. If it's not CK5/6 positive, TTF-1 negative it's not a squamous cell carcinoma of lung. APMIS. 2008;116(6):526-29. Doi: 10.1111/j.1600-0463.2008.00932.x. PMID: 18754327.

[36] Bhatti V, Kwatra KS, Puri S, Calton N. Histopathological spectrum and immunohistochemical profile of lung carcinomas: A 9-year study from a tertiary hospital in north India. Int J Appl Basic Med Res. 2019;9(3):169-75. Doi: 10.4103/ ijabmr.IJABMR_66_19. PMID: 31392181; PMCID: PMC6652278.

[37] Gkika E, Benndorf M, Oerther B, Mohammad F, Beitinger S, Adebahr S, et al. Immunohistochemistry and radiomic features for survival prediction in small cell lung cancer. Front Oncol. 2020;10:1161. Doi: 10.3389/fonc.2020.01161. PMID: 32903606; PMCID: PMC7438800.

PARTICULARS OF CONTRIBUTORS:

1. Tutor, Department of Pathology, Medical College, Baroda, Vadodara, Gujarat, India.

Yogita Vrajlal Kareliya et al., Clinopathological and Immunohistochemical Study of Lung Biopsy

- 2. Assistant Professor, Department of Pathology, Medical College, Baroda, Vadodara, Gujarat, India.
- Professor, Department of Pathology, Medical College, Baroda, Vadodara, Gujarat, India. З. 4.
- Junior Resident, Department of Pathology, Medical College, Baroda, Vadodara, Gujarat, India. Junior Resident, Department of Pathology, Medical College, Baroda, Vadodara, Gujarat, India. 5.
- 6. Junior Resident, Department of Pathology, Medical College, Baroda, Vadodara, Gujarat, India.

NAME, ADDRESS, E-MAIL ID OF THE CORRESPONDING AUTHOR:

Neema Ankur Rana, A-5, Narayan Krupa Society, B/H Pratham Complex, Opp. Tirupatinagar,

Iskon Temple Road, Vadodara-390021, Gujarat, India. E-mail: neem.ankur@gmail.com

AUTHOR DECLARATION:

- Financial or Other Competing Interests: None
- Was Ethics Committee Approval obtained for this study? No
- Was informed consent obtained from the subjects involved in the study? Yes
- For any images presented appropriate consent has been obtained from the subjects. No

PLAGIARISM CHECKING METHODS: [Jain H et al.]

- Plagiarism X-checker: Mar 14, 2023
- Manual Googling: Jul 04, 2023 • iThenticate Software: Jul 08, 2023 (6%)

Date of Submission: Feb 26, 2023 Date of Peer Review: Apr 11, 2023 Date of Acceptance: Jul 09, 2023

ETYMOLOGY: Author Origin

EMENDATIONS: 7

Date of Publishing: Apr 01, 2024

National Journal of Laboratory Medicine. 2024 Apr, Vol-13(2): PO14-PO20

www.njlm.net